

Neural Correlates of Memories of Childhood Sexual Abuse in Women With and Without Posttraumatic Stress Disorder

J. Douglas Bremner, M.D., Meena Narayan, M.D., Lawrence H. Staib, Ph.D., Steven M. Southwick, M.D., Thomas McGlashan, M.D., and Dennis S. Charney, M.D.

Objective: Childhood sexual abuse is very common in our society, but little is known about the long-term effects of abuse on brain function. The purpose of this study was to measure neural correlates of memories of childhood abuse in sexually abused women with and without the diagnosis of posttraumatic stress disorder (PTSD). **Method:** Twenty-two women with a history of childhood sexual abuse underwent injection of [^{15}O]H $_2\text{O}$, followed by positron emission tomography imaging of the brain while they listened to neutral and traumatic (personalized childhood sexual abuse events) scripts. Brain blood flow during exposure to traumatic and neutral scripts was compared for sexually abused women with and without PTSD. **Results:** Memories of childhood sexual abuse were associated with greater increases in blood flow in portions of anterior prefrontal cortex (superior and middle frontal gyri—areas 6 and 9), posterior cingulate (area 31), and motor cortex in sexually abused women with PTSD than in sexually abused women without PTSD. Abuse memories were associated with alterations in blood flow in medial prefrontal cortex, with decreased blood flow in subcallosal gyrus (area 25), and a failure of activation in anterior cingulate (area 32). There was also decreased blood flow in right hippocampus, fusiform/inferior temporal gyrus, supramarginal gyrus, and visual association cortex in women with PTSD relative to women without PTSD. **Conclusions:** These findings implicate dysfunction of medial prefrontal cortex (subcallosal gyrus and anterior cingulate), hippocampus, and visual association cortex in pathological memories of childhood abuse in women with PTSD. Increased activation in posterior cingulate and motor cortex was seen in women with PTSD. Dysfunction in these brain areas may underlie PTSD symptoms provoked by traumatic reminders in subjects with PTSD.

(Am J Psychiatry 1999; 156:1787–1795)

Received Dec. 1, 1998; revision received April 26, 1999; accepted May 4, 1999. From the Departments of Diagnostic Radiology and Psychiatry, Yale University School of Medicine, New Haven, Conn.; the Yale Psychiatric Institute; the National Center for Posttraumatic Stress Disorder, West Haven, Conn.; and Yale/VA PET Center-VA Connecticut Healthcare System. Address reprint requests to Dr. Bremner, Yale/VA PET Center (115A), VA Connecticut Healthcare System, 950 Campbell Ave., West Haven, CT 06516.

Supported by a VA Career Development Award and a General Clinical Research Center Clinical Associate Physician Award to Dr. Bremner and by a grant from the National Center for Posttraumatic Stress Disorder.

The authors thank Eric Anderson for assistance in image processing and analysis; Susan Insall, R.N., M.S.W., Sandi Capelli, R.N., Jacque Piscitelli, M.S., and Michelle Loris, Psy.D., for assistance in patient recruitment and data management; Chin Ng, Ph.D., Robert Soufer, M.D., and Holley Dey, M.D., for assistance with positron emission tomography (PET) instrumentation and methodology; and Dayton Rich, CNMT, and Chris Cooper, CNMT, for assistance in PET image acquisition.

Childhood sexual abuse is extremely common in our society; 16% of women are the victim of rape, attempted rape, or molestation at some time before their 18th birthday (1). Childhood sexual abuse is the most common cause of posttraumatic stress disorder (PTSD), which affects 10% of individuals in this country according to recent nationwide surveys (2). Women with childhood sexual abuse often are troubled by recurrent, intrusive memories of their childhood abuse experiences; increased fearfulness and startle reactions; hypervigilance; difficulty with concentration; and problems with emotional numbing that affect their interpersonal relationships. In spite of the high prevalence of childhood sexual abuse and PTSD in our society, little is known about the long-term effects of abuse on brain function.

Studies in animals have mapped out several interconnected brain regions that are involved in emotion and the stress response. These brain areas, which appear to

have functional significance for PTSD and the response to threat (3, 4), share in common the fact that they mediate different aspects of memory and visuospatial processing. Medial prefrontal cortex consists of several related areas, including orbitofrontal cortex, anterior cingulate (area 25 [subcallosal gyrus], and area 32), and anterior prefrontal cortex (area 9). The medial prefrontal dopaminergic system is one of the most sensitive areas in the brain to even mild stressors (5). Lesions in this area result in a failure to mount the peripheral cortisol and sympathetic response to stress (6–8). This area also has important inhibitory inputs to the amygdala that mediate extinction to fear response. Animals with lesions of the medial prefrontal cortex are unable to extinguish fear responses after trials of fear conditioning (9). Human subjects with lesions of the prefrontal cortex show dysfunction of normal emotions and an inability to relate in social situations that require correct interpretation of the emotional expressions of others (10). These findings suggest that dysfunction of medial prefrontal cortex may play a role in pathological emotions that sometimes follow exposure to extreme stressors such as childhood sexual abuse.

Other brain areas that are interconnected with medial prefrontal cortex play an important role in the stress response. The amygdala plays a central role in conditioned fear responses (7, 11). The declarative memory functions of the hippocampus are important in accurately identifying the signal of potential threat during stress situations. The hippocampus is also involved in fear responses to the context of a stressful situation (12, 13). Stress results in damage to hippocampal neurons with associated deficits in memory (14, 15). Posterior cingulate, parietal and motor cortex, and cerebellum are functionally related to anterolateral prefrontal cortex (superior and middle frontal gyri) (16), mediating visuospatial processing that is critical to survival in life-threatening situations (6, 8). The excessive vigilance seen in PTSD may be associated with increased demands on brain areas involved in visuospatial aspects of memory function and planning of response to potentially threatening stimuli.

Neuroimaging studies have demonstrated abnormalities in brain areas involved in memory in patients with PTSD (17). To date, most of these studies involved male Vietnam combat veterans with PTSD. Patients with combat-related PTSD had smaller hippocampal volume than comparison subjects, on the basis of magnetic resonance imaging (18, 19). Decreased metabolism measured with positron emission tomography (PET) was found at baseline in temporal and prefrontal cortex in patients with combat-related PTSD (20) and in parietal cortex in patients with PTSD and comorbid substance dependence (21). Provocation of PTSD symptoms with the pharmacologic agent yohimbine (which stimulates brain norepinephrine release) resulted in a relative failure of orbitofrontal cortex activation in PTSD patients relative to comparison subjects, as well as in differential functional responses to challenge in temporal, parietal and prefrontal cortex. These findings were consistent

with increased noradrenergic responsiveness to yohimbine in patients with PTSD (20).

Exposure of patients with PTSD to traumatic scripts resulted in increased blood flow in limbic regions (right insula/amygdala region, orbitofrontal cortex, and anterior cingulate) and decreased blood flow in middle temporal and left inferior frontal cortex, as measured with PET (22). A meta-analysis of a variety of anxiety induction tasks in patients with different anxiety disorders did not find activation in anterior cingulate (23), unlike studies of normal subjects, which have consistently reported anterior cingulate activation with emotional and anxiety arousing tasks. Exposure to trauma-related mental imagery in patients with combat-related PTSD resulted in increased blood flow in right amygdala and anterior cingulate and decreased blood flow in middle temporal and left inferior frontal cortex (24). We used PET to measure blood flow during exposure to combat-related slides and sounds in Vietnam combat veterans with and without PTSD and found decreased blood flow in medial prefrontal cortex in subcallosal gyrus (area 25), with a failure of activation in anterior cingulate (area 32), in veterans with PTSD relative to veterans without PTSD. PTSD patients also had relative increases in blood flow in posterior cingulate, motor cortex, inferior parietal cortex, and lingual gyrus (posterior parahippocampus) and decreased blood flow in middle temporal gyrus (25). Studies of subjects with abuse-related PTSD showed smaller hippocampal volume than in healthy comparison subjects (26, 27). The method of reading scripts of traumatic events that are specific to a person's experience has been used to reliably provoke PTSD symptoms and physiological markers such as galvanic skin response in patients with PTSD (28–33).

The purpose of the present study was to use PET in the examination of neural correlates of memories of childhood sexual abuse. Women with a history of childhood sexual abuse listened to scripts of childhood sexual abuse events, and brain blood flow was compared for women with and without PTSD. On the basis of the findings reviewed earlier in this article, we hypothesized that exposure of women with and without PTSD to scripts of childhood sexual abuse would result in group differences in activation patterns in medial prefrontal cortex (subcallosal gyrus and other parts of anterior cingulate), posterior cingulate, motor and parietal cortex, and hippocampus and adjacent cortex.

METHOD

Twenty-two women with a history of severe childhood sexual abuse (rape, genital fondling, or attempted rape before the age of 18) participated in the study. Subjects included women with ($N=10$) and without ($N=12$) PTSD related to childhood sexual abuse. All subjects were recruited through newspaper advertisement. Diagnosis of PTSD was established with the Structured Clinical Interview for DSM-IV (SCID) (34). All subjects gave written informed consent for participation; were free of major medical illness on the basis of history and physical examination, laboratory testing, and ECG; were

not actively abusing substances or alcohol (in the past 6 months); and were free of all medications for at least 4 weeks before the study. Subjects did not discontinue medication for the purposes of participating in the study. Subjects with a serious medical or neurological illness, organic mental disorders or comorbid psychotic disorders, retained metal, a history of head trauma, loss of consciousness, cerebral infectious disease, or dyslexia were excluded. There were no differences in age between the sexually abused women with (mean=35 years, SD=6) and without (mean=32 years, SD=8) PTSD.

History of childhood abuse was assessed with the Early Trauma Inventory. The Early Trauma Inventory is a 56-item clinician-administered interview that assesses physical, emotional, and sexual abuse, as well as general traumatic events. The Early Trauma Inventory has been demonstrated to be reliable and valid in the assessment of childhood trauma (J.D. Bremner et al., unpublished data). As noted earlier, all women had a history of severe sexual abuse, defined as rape, attempted rape, or molestation, before their 18th birthday. However, women with PTSD still had greater severity of sexual abuse, as measured by the Early Trauma Inventory Sexual Abuse Severity Index (for women with PTSD, mean score=948, SD=711; for women without PTSD, mean=71, SD=136). On the basis of the assessment of childhood abuse with the Early Trauma Inventory, the subject, with the assistance of the interviewer, prepared a personalized script of a severe childhood sexual abuse event; the methods used have been previously described (28–33). Two scripts were prepared, each 1 minute in length, that described either two aspects of a single traumatic event that the person experienced or two different events. These scripts were later read aloud to the subject during the scanning session.

Eight (80%) of 10 patients with PTSD met criteria for a lifetime history of major depression and two (20%) for current major depression, according to the SCID interview. One patient (10%) met criteria for a past history of dysthymia. Two of 10 patients fulfilled criteria for lifetime history of panic disorder with agoraphobia and two (20%) for current panic disorder with agoraphobia; one met criteria for lifetime history of panic disorder without agoraphobia. Three patients (30%) fulfilled criteria for a lifetime history of alcohol dependence, one for lifetime polysubstance dependence, one for lifetime marijuana dependence, and one for lifetime cocaine dependence. Among the comparison group of sexually abused women without PTSD, three (25%) of 12 fulfilled criteria for a lifetime history of major depression and none for current major depression, according to the SCID interview. One (8%) of 12 patients fulfilled criteria for current panic disorder with agoraphobia. One of 12 fulfilled criteria for lifetime obsessive-compulsive disorder, one for lifetime generalized anxiety disorder, and one (8%) for lifetime anorexia. One patient met criteria for lifetime marijuana dependence, one patient for lifetime marijuana abuse, and one for lifetime cocaine dependence.

Each subject underwent four scans on a single day. The subject was placed in the scanner with her head in a holder to minimize motion and positioned with the canthomeatal line parallel to an external laser light. An intravenous line was inserted for administration of [^{15}O]H $_2$ O. Following positioning within the camera gantry, a transmission scan of the head was obtained by using an external $^{67}\text{Ga}/^{68}\text{Ge}$ rod source, in order to correct emission data for attenuation due to overlying bone and soft tissue. Ratings on the Subjective Units of Distress Scale (a visual analog scale scored from 0 to 100 for the assessment of current subjective level of distress) were performed every 5 minutes until three successive ratings were unchanged, indicating that the subject had adapted to the study setting. Baseline subjective ratings were then collected, including a 17-item PTSD symptom scale (35), Clinician Administered Dissociative States Scale, a reliable and valid 27-item scale for the measurement of current dissociative states (36), another Subjective Units of Distress Scale, and a visual analog scale (scored from 0 to 100) for the assessment of fear (35).

Subjects then underwent scanning during readings of neutral and traumatic (related to personalized childhood sexual abuse events) scripts. All scripts were 1 minute in length and were read aloud in a normal tone of voice by the research associate who had helped the subjects prepare the traumatic scripts. First, subjects underwent two scans while listening to two different neutral narratives, during which they were instructed to count the number of times they heard

the letter d (data not presented here). Then subjects underwent two scans, during which they listened to two different neutral narratives preceded by instructions to form an image in their mind of the narrative being read and to try to remember as much of the scene as they could. Subjects then underwent two scans, during which they listened to two personalized scripts of their own childhood sexual abuse event; the scripts were again preceded by instructions to form an image in their mind of the narrative being read and to try to remember as much of the scene as they could. A fixed order (neutral scripts followed by childhood abuse scripts) was used for all subjects in order to prevent anxiety elicited by the traumatic scripts from persisting into the neutral scripts.

According to the logic of the study design, differences in brain blood flow between the childhood sexual abuse scripts and the neutral scripts would be secondary to the specific effects of memories of childhood abuse, controlling for other factors, including attention, auditory perception, and comprehension of a coherent verbal narrative.

Ten seconds before administration of [^{15}O]H $_2$ O, subjects received instructions to form an image in their mind of the narrative being read and to try to remember as much of the scene as they could. This was followed by the beginning of the reading of the script, which was 60 seconds in duration. At the same time of the beginning of the reading of the script, subjects received a bolus injection of 30 mCi of [^{15}O]H $_2$ O, followed 10 seconds later by a PET scan acquisition that was 80 seconds in length. The onset of the PET scan acquisition was timed to correspond to the point of maximum rate of increase in uptake of tracer into the brain. The script was timed to effect maximum levels of PTSD symptoms at the time of maximal uptake of tracer in the brain. With the bolus injection method of [^{15}O]H $_2$ O (which has a half-life of 110 seconds), tracer peaks at 10 seconds, with 90% of counts obtained in the first 60 seconds after peak, which is the time during which the scripts were read. In addition, a state of increased PTSD symptoms is expected in the 20 seconds after the end of the script reading. PET imaging was performed with a Posicam PET camera (Positron Corp.) (in plane resolution after filtering, 6-mm full width at half maximum). Subjects then underwent behavioral ratings for the time of the presentation; measures included the Panic Attack Symptom Scale, Clinician Administered Dissociative States Scale, Subjective Units of Distress Scale, fear analog, and PTSD Symptom Scale.

Images were reconstructed and analyzed on a SunSparc workstation through use of statistical parametric mapping (spm96). Images for each patient set were realigned to the first scan of the study session. The mean concentration of radioactivity in each scan was obtained as an area-weighted sum of the concentration of each slice and was adjusted to a nominal value of 50 ml/minute per 100 g. The data underwent transformation into a common anatomical space and were smoothed with a three-dimensional Gaussian filter to 16-mm full width at half maximum. Regional blood flow, with global blood flow as a covariate, was compared between childhood abuse and neutral script conditions for the women with and without PTSD. The interaction between group (PTSD versus non-PTSD) and condition (childhood abuse versus neutral scripts) was also examined. Statistical analyses yielded image data sets in which the values assigned to individual voxels correspond to the *t* statistic (37). Statistical images were displayed with values of *z* score units. A threshold *z* score of 3.09 ($p < 0.001$) was used to examine areas of activation within hypothesized areas. The threshold of *z* score corresponds to a *p* value of < 0.001 for a one-tailed *t* test. Since the current study was a replication of a prior study of combat veterans with PTSD, the direction of change in blood flow was hypothesized a priori, which justifies the use of a one-tailed test. Spm96 employs a fixed-effects analysis that may limit the ability to generalize from the study population; the methodology for mixed random effects has not been published in the literature. Location of areas of activation was identified as the distance from the anterior commissure in millimeters, with *x*, *y*, and *z* coordinates; a standard stereotaxic atlas was used (38).

Behavioral measures (PTSD, Clinician Administered Dissociative States Scale, Subjective Units of Distress Scale, and analog rating scores) were compared for PTSD and comparison subject groups through use of repeated measures analysis of variance, with behavioral state over time (baseline and neutral and traumatic script periods) as the repeated measure.

TABLE 1. Psychological Ratings for Women With and Without PTSD After Listening to Two Neutral Scripts and Two Scripts

Variable	Women With PTSD (N=10)									
	Baseline		Neutral Script				Abuse Script			
			1		2		1		2	
	Mean	SD	Mean	SD	Mean	SD	Mean	SD	Mean	SD
PTSD Symptom Scale	19.0	7.9	17.7	5.3	17.4	5.3	30.0	7.0	34.8	10.9
Intrusions	1.1	0.3	1.1	0.3	1.1	0.3	2.5	0.7	3.0	1.1
Clinician Administered Dissociative States Scale	2.3	2.1	1.8	1.6	1.7	1.6	6.7	6.8	9.7	7.3
Fear (analog scale)	25.0	32.5	15.0	27.5	15.0	20.0	60.0	35.0	55.0	42.5
Anxiety (analog scale)	32.5	35.0	27.5	25.0	27.5	30.0	77.5	17.5	82.5	17.5
Subjective Units of Distress Scale	29.1	27.6	27.1	29.3	33.0	34.3	63.2	27.6	64.3	27.7

^a Significant main effect for time ($p < 0.05$).^b Significant main effect for diagnosis ($p < 0.05$).**FIGURE 1. PTSD Symptom Scale Scores for Women With and Without PTSD During Baseline and During Readings of Neutral Scripts and Scripts Related to Their Sexual Abuse During Childhood**

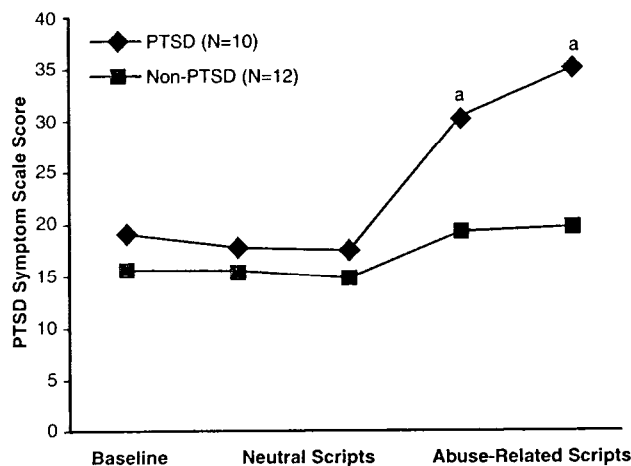

^a There was a significant increase in PTSD symptoms during the traumatic scripts in women with PTSD relative to women without PTSD (group-by-time interaction: $F = 7.88$, $df = 4, 80$, $p < 0.001$).

RESULTS

Sexually abused women with PTSD had greater responses to scripts than sexually abused women without PTSD for PTSD symptoms (figure 1), as well as for symptoms of anxiety and fear (table 1).

Exposure to scripts of childhood sexual abuse resulted in increased blood flow in posterior cingulate (area 31) and anterolateral prefrontal cortex (superior and middle frontal gyri bilaterally, areas 9 and 10) in women with PTSD (z score > 3.00 , $N = 40$, $p < 0.001$) (table 2) but not in women without PTSD (table 3). Direct comparison of activation between women with and without PTSD showed that these patterns of activation were greater in the PTSD group (i.e., significant group-by-task interaction) (table 4, figure 2). There were also significant differences between the groups in left motor cortex (Brodmann's areas 4 and 6) (z score > 3.00 , $N = 88$, $p < 0.001$) (table 4, figure 2) (Brodmann's areas here and throughout are approximate). Women with PTSD had decreased blood flow in medial prefrontal cortex (subcallosal gyrus [area 25], which is a component of the in-

ferior portion of anterior cingulate), with a failure of activation in an adjacent portion of anterior cingulate, area 32 (table 2 and table 4). There was also decreased blood flow in a portion of parietal cortex (supramarginal gyrus [area 40]), right hippocampus, visual association cortex (area 19), fusiform gyrus/inferior temporal gyrus (area 20), and dorsolateral prefrontal cortex (areas 6 and 8) (z score > 3.00 , $N = 40$, $p < 0.001$) (table 3). Again, contrasts between the non-PTSD and PTSD groups showed significant differences between the groups in these areas (table 4, figure 3).

Activation in cerebellum, thalamus, uncus, left inferior frontal gyrus, and temporal pole with memories of childhood sexual abuse was nonspecifically seen in both women with and without PTSD (table 2 and table 3).

DISCUSSION

While listening to scripts of childhood sexual abuse events, women with PTSD related to childhood sexual abuse demonstrated increased activation in posterior cingulate, anterolateral prefrontal cortex (Brodmann's areas 6 and 9), and motor cortex. Women with PTSD showed a deactivation in subcallosal gyrus region of anterior cingulate (area 25), with a failure in activation in adjacent anterior cingulate (area 32), as well as deactivation in right hippocampus, fusiform/inferior temporal gyrus, supramarginal gyrus, and visual association cortex. These changes were greater than those seen in sexually abused women without PTSD. Both sexually abused women with and without PTSD showed activation in cerebellum, temporal pole, left inferior frontal gyrus, and thalamus, suggesting that this is a generalized neural response to memories of upsetting childhood sexual abuse experiences that is not specific to the pathological state of PTSD.

These findings are consistent with our previous study of combat veterans with PTSD who were exposed to combat-related slides and sounds (25), as well as with findings from other PET studies. In both studies we found increased activation in posterior cingulate and motor cortex, failure of activation in anterior cingulate, and decreased blood flow in subcallosal gyrus and visual association cortex with traumatic stimuli in subjects with PTSD relative to subjects without PTSD. Posterior cingulate has been found to play a role in

Describing Their Childhood Sexual Abuse

Women Without PTSD (N=12)										
Baseline		Neutral Script				Abuse Script				F (df=4, 80)
		1		2		1		2		
Mean	SD	Mean	SD	Mean	SD	Mean	SD	Mean	SD	
15.6	3.2	15.3	2.4	14.8	1.2	19.2	9.2	19.6	8.5	7.88 ^{a,b,c}
1.0	0.0	1.0	0.0	1.0	0.0	1.8	1.1	1.6	0.7	6.76 ^{a,b,c}
0.3	0.6	0.3	0.6	0.8	1.6	3.7	7.0	2.5	5.7	2.23 ^{b,c}
7.5	20.0	5.0	10.0	2.5	7.5	5.0	10.0	0.4	0.9	5.28 ^{a,b,c}
15.0	22.5	7.5	15.0	10.0	17.5	22.5	32.5	22.5	35.0	3.91 ^{a,b,c}
17.8	23.3	7.9	11.8	7.9	9.9	28.2	30.8	25.3	30.2	2.73 ^{a,b}

^cSignificant time-by-diagnosis interaction ($p < 0.05$).

emotional processing in normal subjects, as measured by response to watching a film of a bank robbery (39) or listening to threat-related words (40). In addition, increased blood flow in right posterior cingulate was found in normal subjects listening to highly personal autobiographical events (41), which is similar to listening to autobiographical traumatic events in the current study. Posterior cingulate also plays an important role in visuospatial processing (6, 8) and is therefore an important component of preparation for coping with a physical threat, a response that is heightened in PTSD (42). Motor cortex activation may represent the neural correlate of preparation for action. Parietal cortex is involved in spatial memory and visuospatial processing (43). In our prior study (25) we found greater activation in left inferior parietal lobule in subjects with PTSD, whereas the current study showed decreased blood flow in an adjacent parietal area, right supramarginal gyrus. Parietal lobe is involved in modulation of arousal (44), and lesions in the right inferior parietal lobule were correlated with impairments in identification of negative emotion (45). Increased blood flow was also found in prefrontal cortex in the current study. Middle/inferior frontal gyrus has been implicated in encoding and retrieval of verbal memories, with several studies showing a lateralization for encoding on the left and retrieval on the right (46). We found increased function in this area in PTSD, which may represent a neural correlate of the strength of remembrance in the PTSD group. The areas reviewed previously (motor, parietal, prefrontal, and visual association cortex, and posterior cingulate) are functionally linked and may operate together in the mediation of traumatic remembrance in PTSD patients (4, 16).

A number of PET studies have implicated medial prefrontal cortex in stress and emotion (47–51). We found dysfunction in this area in two studies of PTSD patients, whereas failure of activation or decreased baseline function was found in a meta-analysis of patients with anxiety disorders (23) and in patients with depression (52, 53). This area has been implicated in emotion and social behavior (10) as well as regulation of the peripheral glucocorticoid and sympathetic response to stress (6, 8, 54). Medial prefrontal cortex also has inhibitory connections to the amygdala (6, 8, 54–56) that play a role in extinction of fear responding (9, 57). Dysfunction of medial prefrontal cortex may

TABLE 2. Brain Areas of Increased and Decreased Blood Flow During Evoked Memories of Childhood Sexual Abuse in Women Without PTSD (N=12)

Women without PTSD (n = 15)					
Blood Flow and z Score ^a	Talairach Coordinate			Brain Region	Brodmann's Area
	x	y	z		
Increased blood flow					
4.79	52	12	-18	Right superior temporal (temporal pole)	38
4.01	10	-8	-4	Hypothalamus	
3.45	2	-26	6	Thalamus (dorsal medial)	
3.44	2	-30	-8	Periaqueductal gray region	9
4.10	6	-64	-24	Cerebellar vermis	
3.98	40	-82	-38	Cerebellum	
3.53	54	-44	-50		8, 9
3.22	56	-50	-44		
3.81	-8	58	24	Left superior frontal gyrus	
3.58	8	48	32	Right superior frontal gyrus	47
3.39	-30	14	-14	Left inferior frontal gyrus/uncus	
3.35	-4	52	-4	Anterior cingulate	32, 10
3.12	-68	-6	-10	Left middle temporal gyrus	
Decreased blood flow					
5.56	40	24	34	Right middle frontal gyrus	9, 10
3.83	26	26	26		
3.29	48	48	18		
3.17	46	46	24		6
4.53	-12	0	54	Left middle frontal gyrus	
4.30	44	-24	44	Right somatosensory cortex	
5.41	-38	-38	30	Left inferior parietal lobule	40
4.81	-30	-60	40		
2.84	-48	-10	60		
3.51	-38	-38	28		37
3.89	-38	-38	-18	Left fusiform gyrus	
4.43	56	-34	-18	Right inferior temporal gyrus	
4.15	40	-60	-2		19, 20
3.42	52	-54	-10		
3.79	-18	-18	8	Left thalamus (ventral, posterior, lateral)	

^a z score > 3.09, $p < 0.001$. All analyses included 48 observations.

TABLE 3. Brain Areas of Greater Increases and Decreases in Blood Flow During Evoked Memories of Childhood Sexual Abuse in Women With (N=10) Than Without (N=12) PTSD

Difference in Blood Flow and z Score ^a	Talairach Coordinate			Brain Region	Brodmann's Area
	x	y	z		
Greater increase in PTSD group ^b					
3.88	-20	40	36	Left superior frontal gyrus	9
3.14	18	36	16	Right superior frontal gyrus	9
3.39	-34	8	54	Left middle frontal gyrus	6
3.15	-36	18	52		
3.72	-10	-34	30	Left posterior cingulate	31
3.28	0	-20	38	Posterior cingulate	24, 31
3.01	16	-38	42	Right posterior cingulate	31
3.18	-32	-14	40	Left precentral (motor) gyrus	4, 6
3.09	-68	-46	18	Left superior temporal gyrus	22
Greater decrease in PTSD group ^c					
4.37	36	-90	8	Right middle occipital gyrus	19
4.22	38	-84	-20	Cerebellum	
	52	-44	-50	Cerebellum	
	58	-54	-40		
3.46	-42	-64	-16	Cerebellum	
				Left middle occipital gyrus	19
	-34	-72	-4		
	-24	-90	-20	Cerebellum	
3.24	20	-50	-20	Cerebellum	
				Right supra-marginal gyrus	40
4.12	56	-42	48		
	48	-54	32		
	64	-26	36	Right postcentral (sensory) gyrus	1, 2
3.97	44	12	0	Right insula	
				Right inferior frontal gyrus	44
	44	14	12		
3.42	20	22	-10	Right subcallosal gyrus	25
				Anteromedial frontal	11
3.15	6	54	-18		
				Right fusiform gyrus	20
3.39	56	-18	-26		
				Right inferior temporal gyrus	20
	70	-24	-18		
3.38	16	-4	-18	Right hippocampus region	
3.27	34	16	60	Right superior frontal gyrus	6

^a z score > 3.09, p < 0.001. All analyses included 88 observations.^b Blood flow increased or unchanged in PTSD group and unchanged or decreased in non-PTSD group.^c Blood flow unchanged or decreased in PTSD group and increased or unchanged in non-PTSD group.

represent a neural correlate of the failure of extinction to fear responding, as well as other pathological emotions in PTSD.

Decreased blood flow was seen in right hippocampus in women with PTSD during exposure to scripts of childhood sexual abuse. Multiple studies now have

TABLE 4. Brain Areas of Increased and Decreased Blood Flow During Evoked Memories of Childhood Sexual Abuse in Women With PTSD (N=10)

Blood Flow and z Score ^a	Talairach Coordinate			Brain Region	Brodmann's Area
	x	y	z		
Increased blood flow					
5.02	38	2	-22	Right uncus/ temporal pole	28, 38
4.82	-28	14	-14	Left inferior frontal gyrus/uncus	47
4.72	-62	2	-22	Left middle temporal gyrus	21
4.44	-58	10	-18	Left superior temporal gyrus (temporal pole)	38
4.48	8	46	32	Right superior frontal gyrus	8, 9
3.10	-18	42	36	Left superior frontal gyrus	9
3.39	-4	10	16	Left thalamus (central medial)	
3.28	-12	-16	-2		
3.24	-8	-4	6		
3.38	-2	-50	-18	Cerebellum (vermis)	
Decreased blood flow					
5.98	54	-40	-44	Fusiform gyrus/ cerebellum	
5.50	60	-26	-24	Right fusiform gyrus	20
5.31	-64	-34	-26	Left fusiform gyrus	20
4.89	48	-52	34	Supramarginal gyrus	40
3.86	-6	0	56	Left superior frontal gyrus	6
4.91	46	14	44	Right middle frontal gyrus	6, 8, 9
4.89	40	26	32		
4.56	38	16	58		
4.36	-36	-74	4	Left middle occipital gyrus (visual association)	19
3.92	20	24	-12	Right subcallosal gyrus	25
3.37	22	-18	-16	Right hippocampus	
3.34	18	-4	-18		
3.16	44	-48	-50	Cerebellum	

^a z score > 3.09, p < 0.001. All analyses included 40 observations.

shown smaller hippocampal volume and deficits in declarative memory function consistent with impaired hippocampal function in PTSD (18, 19, 26, 27), whereas animal studies have implicated the hippocampus in emotional responses to the context of a stressful environment (12, 13). In a previous PET study we found decreased metabolism in hippocampus with yohimbine (which stimulates brain norepinephrine release) in PTSD (20). We also found decreased blood flow in visual association cortex (middle occipital gyrus, area 19) in women with PTSD, whereas women without PTSD had an increase in blood flow in this area, during script-induced remembrance of childhood sexual abuse. Women with PTSD may attempt to dispel visual images of upsetting events to a greater extent than sexually abused women without PTSD. We also found deactivation of another brain area involved in complex visual processing, fusiform gyrus/inferior

FIGURE 2. Statistical Parametric Map Overlaid on a Magnetic Resonance Image Template of Areas of Significant Interaction Between PTSD Diagnosis and Condition, Showing Areas of Relative Increase in PTSD^a



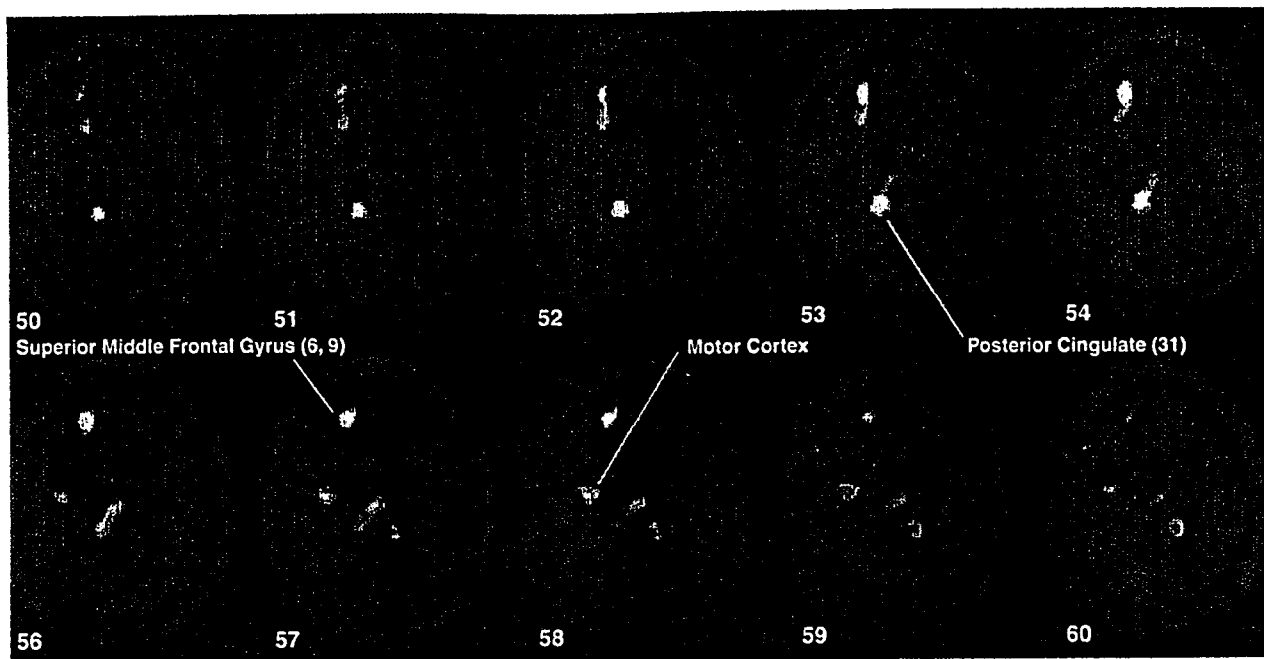

^a Areas of yellow and white represent regions in which there were significant interactions between condition (traumatic versus neutral) and group (PTSD versus non-PTSD) (z score > 3.09 ; $N=88$; $p < 0.001$). Greater increases in blood flow were seen in superior and middle frontal gyrus (areas 6 and 9), posterior cingulate, and motor cortex in women with PTSD than in women without PTSD.

temporal gyrus, that is specifically involved in memory of faces. Decreased blood flow in this area may have occurred in PTSD for reasons that are similar to those for visual association cortex.

As previously shown in a variety of anxiety-inducing techniques, exposure to traumatic scripts resulted in a nonspecific activation in cerebellum, thalamus, and temporal pole that was seen in both PTSD and non-PTSD subjects (23, 25, 51, 58). Cerebellum has important connections to anterolateral prefrontal cortex via thalamus that mediate a role in cognition that has been underappreciated (59, 60). Temporal pole (Brodmann's area 38) has been implicated in autobiographical memory in normal subjects (41).

The current study did not demonstrate activation of the amygdala, a brain area that has been implicated in conditioned fear responses in animals. One prior PET study showed activation of an area involving right amygdala and insula in PTSD patients exposed to traumatic scripts (22). Because of the absence of a control group in that study, it is not possible to say that increased amygdala activation is specific to PTSD. The authors also pointed out that because of limitations of PET resolution and the small size of the amygdala, the activation could be related primarily to insular activity, and they suggested that the finding should be replicated. Reiman et al. (50) argued that in healthy subjects, amygdala is activated by exteroceptive emotional cues rather than recall, consistent with present findings. PET studies in normal subjects have shown that

amygdala activation during encoding of emotional films was correlated with recall of encoded material. The authors argued that on the basis of their data, the amygdala was involved in encoding of the emotional significance of events but not in recall per se (61). This would be consistent with the current study and our prior report in which recall of traumatic events was not associated with increased amygdala activation. Inconsistent findings have also been found related to fear-conditioned startle in PTSD, a physiological response that is known in animals to be mediated by the central nucleus of the amygdala. Although fear conditioning is a compelling model for the anxiety disorders, it may be an oversimplistic model for the complexity of pathological emotions in PTSD.

One important question in the PTSD field is why different people exposed to the same level of stress do not all develop PTSD. One factor that has been proposed to explain this fact is that different levels of vulnerability explain susceptibility to the development of PTSD. The current study does not answer the question of whether differences in level of vulnerability to PTSD underlie differences in our PTSD and non-PTSD groups or differences in the disorder per se. In addition, the PTSD group had higher sexual abuse severity scores on the Early Trauma Inventory, even though both groups were exposed to arguably severe trauma (rape or molestation before age 18), so the differences between the groups may be attributable to differences in severity of exposure to trauma.

FIGURE 3. Statistical Parametric Map Overlaid on a Magnetic Resonance Image Template of Areas of Significant Interaction Between PTSD Diagnosis and Condition, Showing Areas of Relative Decrease in PTSD^a



^a Areas of yellow and white represent regions in which there were significant interactions between condition (traumatic versus neutral) and group (PTSD versus non-PTSD) (z score > 3.09 ; $N = 88$; $p < 0.001$). There were greater decreases in blood flow in medial prefrontal cortex (including subcallosal gyrus [area 25] and a portion of anteromedial frontal [orbitofrontal] cortex) in women with PTSD than in women without PTSD. Decreases were also seen in visual association cortex, right insula/inferior frontal gyrus, fusiform gyrus, and right hippocampus region (z score > 3.09 , $N = 88$, $p < 0.001$).

REFERENCES

- McCauley J, Kern DE, Kolodner K, Dill L, Schroeder AF, DeChant HK, Ryden J, Derogatis LR, Bass EG: Clinical characteristics of women with a history of childhood abuse: unhealed wounds. *JAMA* 1997; 277:1362–1368
- Kessler RC, Sonnega A, Bromet E, Hughes M, Nelson CB: Posttraumatic stress disorder in the national comorbidity survey. *Arch Gen Psychiatry* 1995; 52:1048–1060
- Pitman RK: Posttraumatic stress disorder, hormones, and memory (editorial). *Biol Psychiatry* 1989; 26:221–223
- Bremner JD, Krystal JH, Southwick SM, Charney DS: Functional neuroanatomical correlates of the effects of stress on memory. *J Trauma Stress* 1995; 8:527–554
- Roth RH, Tam SY, Ida Y, Yang JX, Deutch AY: Stress and the mesocorticolimbic dopamine systems. *Ann NY Acad Sci* 1988; 537:138–147
- Vogt BA, Finch DM, Olson CR: Functional heterogeneity in cingulate cortex: the anterior executive and posterior evaluative regions. *Cereb Cortex* 1992; 2:435–443
- LeDoux JL: Emotional memory: in search of systems and synapses. *Ann NY Acad Sci* 1993; 149–157
- Devinsky O, Morrell MJ, Vogt BA: Contributions of anterior cingulate to behavior. *Brain* 1995; 118:279–306
- Morgan MA, Romanski LM, LeDoux JE: Extinction of emotional learning: contribution of medial prefrontal cortex. *Neurosci Lett* 1993; 163:109–113
- Damasio H, Grabowski T, Frank R, Galaburda AM, Damasio AR: The return of Phineas Gage: clues about the brain from the skull of a famous patient. *Science* 1994; 264:1102–1105
- Davis M: The role of the amygdala in fear and anxiety. *Ann Rev Neurosci* 1992; 15:353–375
- Phillips RG, LeDoux JE: Differential contribution of amygdala and hippocampus to cued and contextual fear conditioning. *Behav Neurosci* 1992; 106:274–285
- Kim JJ, Fanselow MS: Modality-specific retrograde amnesia of fear. *Science* 1992; 256:675–677
- McEwen BS, Gould EA, Sakai RR: The vulnerability of the hippocampus to protective and destructive effects of glucocorticoids in relation to stress. *Br J Psychiatry* 1992; 160:18–24
- Sapolsky RM: Why stress is bad for your brain. *Science* 1996; 273:749–750
- Selemon LD, Goldman-Rakic PS: Common cortical and subcortical targets of the dorsolateral prefrontal and posterior parietal cortices in the rhesus monkey: evidence for a distributed neural network subserving spatially guided behavior. *J Neurosci* 1988; 8:4049–4068
- Bremner JD: Neuroimaging in posttraumatic stress disorder. *Psychiatr Annals* 1998; 28:445–450
- Bremner JD, Randall P, Scott TM, Bronen RA, Seibyl JP, Southwick SM, Delaney RC, McCarthy G, Charney DS, Innis RB: MRI-based measurement of hippocampal volume in patients with combat-related posttraumatic stress disorder. *Am J Psychiatry* 1995; 152:973–981
- Gurvits TG, Shenton MR, Hokama H, Ohta H, Lasko NB, Gilbertson MW, Orr SP, Kikinis R, Lolesz FA, McCarley RW, Pitman RK: Magnetic resonance imaging study of hippocampal volume in chronic combat-related posttraumatic stress disorder. *Biol Psychiatry* 1996; 40:192–199
- Bremner JD, Innis RB, Ng CK, Staib L, Duncan J, Bronen R, Zupal G, Rich D, Krystal JH, Dey H, Soufer R, Charney DS: PET measurement of central metabolic correlates of yohimbine administration in posttraumatic stress disorder. *Arch Gen Psychiatry* 1997; 54:246–256
- Semple WE, Goyer PF, McCormick R, Compton-Toth B, Morris E, Donovan B, Muswick G, Nelson D, Garnett ML, Sharkoff J, Leisure G, Miraldi F, Schulz SC: Attention and regional cerebral blood flow in posttraumatic stress disorder patients with substance abuse histories. *Psychiatr Res Neuroimaging* 1996; 67:17–28

22. Rauch SL, van der Kolk BA, Fisler RE, Alpert NM, Orr SP, Savage CR, Fischman AJ, Jenike MA, Pitman RA: A symptom provocation study of posttraumatic stress disorder using positron emission tomography and script driven imagery. *Arch Gen Psychiatry* 1996; 53:380-387
23. Rauch SL, Savage CR, Alpert NM, Fischman AJ, Jenike MA: The functional neuroanatomy of anxiety: a study of three disorders using positron emission tomography and symptom provocation. *Biol Psychiatry* 1997; 42:446-452
24. Shin LM, Kosslyn SM, McNally RJ, Alpert NM, Thompson WL, Rauch SL, Macklin ML, Pitman RK: Visual imagery and perception in posttraumatic stress disorder: a positron emission tomographic investigation. *Arch Gen Psychiatry* 1997; 54:233-237
25. Bremner JD, Staib L, Kaloupek D, Southwick SM, Soufer R, Charney DS: Neural correlates of exposure to traumatic pictures and sound in Vietnam combat veterans with and without posttraumatic stress disorder: a positron emission tomography study. *Biol Psychiatry* 1999; 45:806-816
26. Bremner JD, Randall P, Vermetten E, Staib L, Bronen RA, Mazure CM, Capelli S, McCarthy G, Innis RB, Charney DS: MRI-based measurement of hippocampal volume in posttraumatic stress disorder related to childhood physical and sexual abuse: a preliminary report. *Biol Psychiatry* 1997; 41:23-32
27. Stein MB, Koverola C, Hanna C, Torchia MG, McClarty B: Hippocampal volume in women victimized by childhood sexual abuse. *Psychol Med* 1997; 27:951-959
28. Pitman RK, Orr SP, Foa DF, de Jong JB, Claiborn JM: Psychophysiological assessment of posttraumatic stress disorder imagery in Vietnam combat veterans. *Arch Gen Psychiatry* 1987; 44:970-975
29. Orr SP, Pitman RK, Lasko NB, Herz LR: Psychophysiological assessment of posttraumatic stress disorder imagery in World War II veterans. *J Abnorm Psychol* 1993; 102:152-159
30. Pitman RK, Orr SP, Foa DF, Altman B, de Jong JB, Herz LR: Psychophysiological responses to combat imagery of Vietnam veterans with posttraumatic stress disorder versus other anxiety disorders. *J Abnorm Psychol* 1990; 99:49-54
31. Kaloupek D, Bremner JD: Psychophysiology research methods in posttraumatic stress disorder, in *Trauma Research Methodology*. Edited by Carlson E. Lutherville, Md, Sidran Press, 1996, pp 82-104
32. Shalev AY, Orr SP, Pitman RK: Psychophysiological assessment of traumatic imagery in Israeli civilian patients with posttraumatic stress disorder. *Am J Psychiatry* 1993; 150:620-624
33. Prins A, Kaloupek DG, Keane TM: Psychophysiological evidence for autonomic arousal and startle in traumatized adult populations, in *Neurobiological and Clinical Consequences of Stress: From Normal Adaptation to PTSD*. Edited by Friedman MJ, Charney DS, Deutch AY. New York, Raven Press, 1995, pp 291-314
34. Spitzer RL, Williams JBW, Gibbon M: Structured Clinical Interview for DSM-IV (SCID). New York, New York State Psychiatric Institute, Biometrics Research, 1995
35. Southwick SM, Krystal JH, Morgan CA, Johnson D, Nagy LM, Nicolaou A, Heninger GR, Charney DS: Abnormal noradrenergic function in posttraumatic stress disorder. *Arch Gen Psychiatry* 1993; 50:266-274
36. Bremner JD, Krystal JH, Putnam F, Southwick SM, Marmar C, Charney DS, Mazure CM: Measurement of dissociative states with the Clinician Administered Dissociative States Scale (CADSS). *J Trauma Stress* 1998; 11:125-136
37. Friston K, Frith C, Liddle P, Frackowiak R: Comparing functional (PET) images: the assessment of significant change. *J Cereb Blood Flow Metab* 1991; 11:690-699
38. Talairach J, Tournoux P: *Co-Planar Stereotaxic Atlas of the Human Brain: Three-Dimensional Proportional System*. Stuttgart, Germany, Georg Thieme, 1988
39. Fischer H, Wik G, Fredrikson M: Functional neuroanatomy of robbery re-experience: affective memories studied with PET. *Neuroreport* 1996; 7:2081-2086
40. Maddock RJ, Buonocore MH: Activation of left posterior cingulate gyrus by the auditory presentation of threat-related words: an fMRI study. *Psychiatr Res* 1997; 75:1-14
41. Fink GR, Markowitsch HJ, Reinkemeier M, Bruckbauer T, Kessler J, Heiss WD: Cerebral representation of one's own past: neural networks involved in autobiographical memory. *J Neurosci* 1996; 16:4275-4282
42. Lang PJ, Levin DN, Miller GA, Kozak MJ: Fear behavior, fear imagery, and the psychophysiology of emotion: the problem of affective response integration. *J Abnorm Psychol* 1983; 92:276-306
43. Jonides J, Smith EE, Koeppe RA, Awh E, Minoshima S, Mintun MA: Spatial working memory in humans as revealed by PET. *Nature* 1993; 363:623-625
44. Heilman KM: The neurobiology of emotional experience. *J Neuropsychiatry Clin Neurosci* 1997; 9:439-448
45. Adolphs R, Damasio H, Tranel D, Damasio AR: Cortical systems for the recognition of emotion in facial expressions. *J Neurosci* 1996; 16:7678-7687
46. Tulving E, Kapur S, Craik FIM, Moscovitch M, Houle S: Hemispheric encoding/retrieval asymmetry in episodic memory: positron emission tomography findings. *Proc Natl Acad Sci USA* 1994; 91:2016-2020
47. George MS, Ketter TA, Parekh PI, Horwitz B, Herscovitch P, Post RM: Brain activity during transient sadness and happiness in healthy women. *Am J Psychiatry* 1995; 152:341-351
48. George MS, Ketter TA, Gill DS, Haxby JV, Ungerleider LG, Herscovitch P, Post R: Brain regions involved in recognizing facial emotion or identity: an oxygen-15 PET study. *J Neuropsychiatry Clin Neurosci* 1993; 5:384-394
49. Lane RD, Reiman EM, Ahern GL, Schwartz GE, Davidson RJ: Neuroanatomical correlates of happiness, sadness, and disgust. *Am J Psychiatry* 1997; 154:926-933
50. Reiman EM, Lane RD, Ahern GL, Schwartz GE, Davidson RJ, Friston KJ, Yun L-S, Chen K: Neuroanatomical correlates of externally and internally generated human emotion. *Am J Psychiatry* 1997; 154:918-925
51. Benkelfat C, Bradwejn J, Meyer E, Ellenbogen M, Milot S, Gjedde A, Evans A: Functional neuroanatomy of CCK₄-induced anxiety in normal healthy volunteers. *Am J Psychiatry* 1995; 152:1180-1184
52. Drevets WC, Price JL, Simpson JR Jr, Todd RD, Reich T, Vanier M, Raichle ME: Subgenual prefrontal cortex abnormalities in mood disorders. *Nature* 1997; 386:824-827
53. Mayberg HS, Brannan SK, Mahurin RK, Jerabek PA, Brickman JS, Tekell JL, Silva JA, McGinnis S, Glass TG, Martin CC, Fox PT: Cingulate function in depression: a potential predictor of treatment response. *Neuroreport* 1997; 8:1057-1061
54. Sesack SR, Deutch AY, Roth RH, Bunney BS: Topographic organization of the efferent projections of the medial prefrontal cortex in the rat: an anterograde tract-tracing study using Phaseolus vulgaris leucoagglutinin. *J Comp Neurol* 1989; 290:213-242
55. Carmichael ST, Price JL: Architectonic subdivision of the orbital and medial prefrontal cortex in the macaque monkey. *J Comp Neurol* 1994; 346:366-402
56. Carmichael ST, Price JL: Limbic connections of the orbital and medial prefrontal cortex in macaque monkeys. *J Comp Neurol* 1995; 363:615-641
57. Morgan MA, LeDoux JE: Differential contribution of dorsal and ventral medial prefrontal cortex to the acquisition and extinction of conditioned fear in rats. *Behav Neurosci* 1995; 109:681-688
58. Reiman EM, Raichle ME, Robins E, Butler FK, Herscovitch P, Fox P, Perlmutter J: The application of positron emission tomography to the study of panic disorder. *Am J Psychiatry* 1986; 143:469-477
59. Leiner HC: Reappraising the cerebellum: what does the hind-brain contribute to the forebrain? *Behav Neurosci* 1989; 103:998-1008
60. Ashkomoff NA, Courchesne E: A new role for the cerebellum in cognitive operations. *Behav Neurosci* 1992; 106:731-738
61. Cahill L, Haier RJ, Fallon J, Alkire MT, Tang C, Keator D, Wu J, McGaugh JL: Amygdala activity at encoding correlated with long-term, free recall of emotional information. *Proc Natl Acad Sci USA* 1996; 93:8016-8021